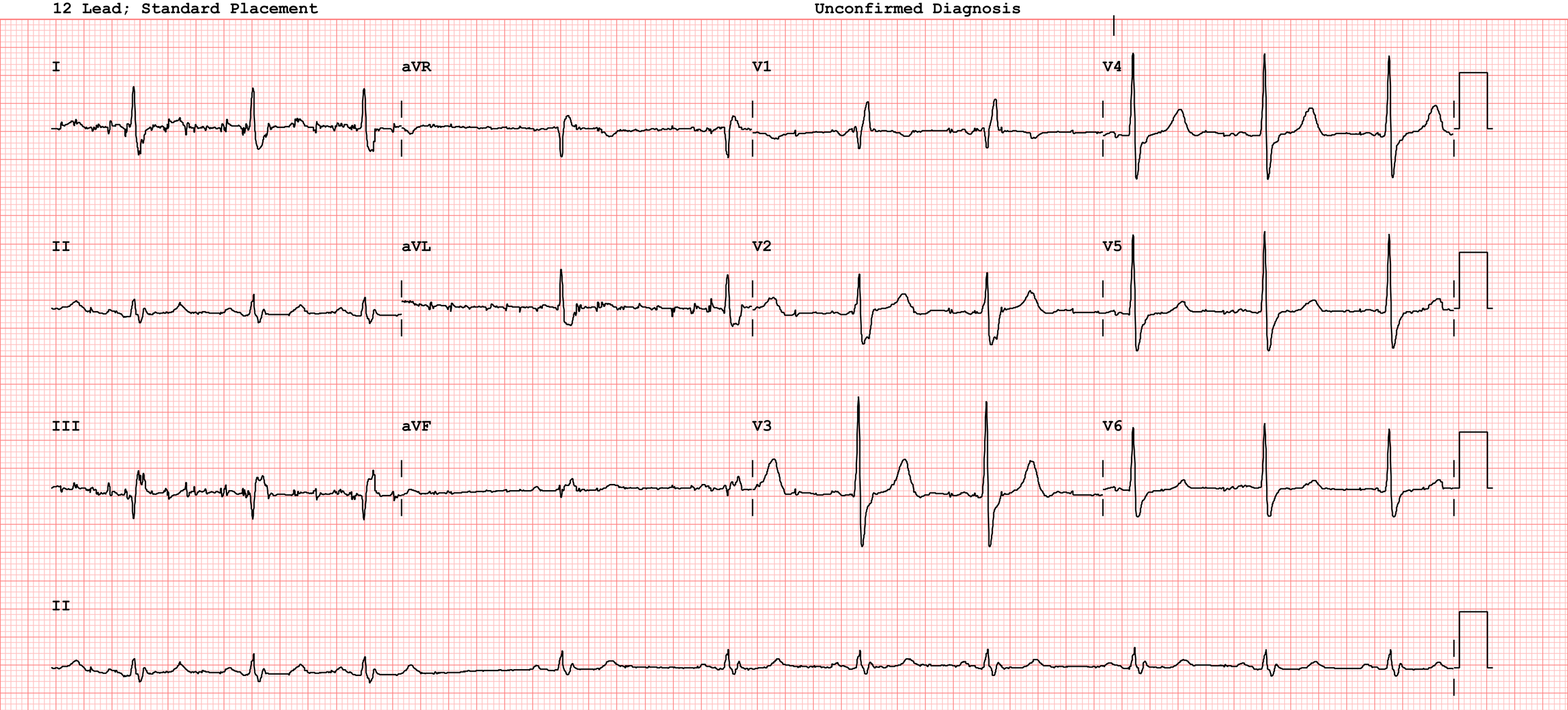
SRI K SATHYANARAYANA RAO 02/01/2024 13:05:47

85 Years Male SRINIVASA HEART CENTRE,HNK,WGL.

Rate	64	. SINUS RHYTHM	normal P axis, V-rate 50- 99
RR	938	. RIGHT BUNDLE BRANCH BLOCK	QRSd>120, terminal axis(90,270)
PR	161		
QRSD	167		
QT	464		
QTcB	479		
QTcF	474		
--AXIS--			
P	61		
QRS	12		
T	30		

- ABNORMAL ECG -

12 Lead; Standard Placement Unconfirmed Diagnosis



Device: Speed: 25 mm/sec Limb: 10 mm/mV Chest: 10.0 mm/mV F 60~ 0.15-150 Hz 100B CL P?